ISSN PRINT 2319 1775 Online 2320 7876

Research Paper

© 2012 IJFANS. All Rights Reserved, Journal Volume 11, Iss 09, 2022

## IDENTIFYING BRAIN TUMOUR USING MRI IMAGES

<sup>1</sup>Kommu Manikanta, <sup>2</sup>Panakallapatee Sai Kumar, <sup>3</sup>Kavali Ramappa Lokesh, <sup>4</sup>Dasari Vidhyasagari <sup>1,2,3,4</sup>Assistant Professor Department of CSE

Tadipatri Engineering College, Tadipatri, AP

#### ABSTRACT

The detection, segmentation, and extraction from Magnetic Resonance Imaging (MRI) images of contaminated tumor areas are significant concerns; however, a repetitive and extensive task executed by radiologists or clinical experts relies on their expertise. Image processing concepts can imagine the various anatomical structure of the human organ. Detection of human brain abnormal structures by basic imaging techniques is challenging. In this paper, a Fully Automatic Heterogeneous Segmentation using Support Vector Machine (FAHS-SVM) has been proposed for brain tumor segmentation based on deep learning techniques. The present work proposes the separation of the whole cerebral venous system into MRI imaging with the addition of a new, fully automatic algorithm based on structural, morphological, and relaxometry details. The segmenting function is distinguished by a high level of uniformity between anatomy and the neighboring brain tissue. ELM is a type of learning algorithm consisting of one or more layers of hidden nodes. Such networks are used in various areas, including regression and classification. In brain MRI images, the probabilistic neural network classification system has been utilized for training and checking the accuracy of tumor detection in images. The numerical results show almost 98.51% accuracy in detecting abnormal and normal tissue from brain Magnetic Resonance images that demonstrate the efficiency of the system suggested.

**Keywords:** Brain Tumor Detection. Classification, Segmentation, Deep learning. ELM.

#### I. INTRODUCTION

# The Importance and Significance of Detecting **Brain Tumors**

In clinical studies on brain anatomy, MRI has become a crucial tool [1]. The high resolution, contrast, and clear separation of the soft tissue enable doctors to identify specific diseases accurately [2]. For understanding pathology, for assessing evolutionary trends, for preparation, the best surgical method or alternatives possible, an exact segmentation of the pathological and healthy tissues that comprise the Magnetic Resonance image are necessary [3]. Automated segmentation methods are a helpful solution to help management with unreliable degrees of automation to trace the boundaries of various tissue areas, and by allowing automated volumetric of pathologic MRI signal analysis [4]. The tumor represents uncontrolled cancer cell growth in any part of the body, while a tumor in the brain is an abandoned brain cell growth Benign or malignant may be a brain tumor [5]. The

benign brain tumor is structurally similar and does not include active (cancer) cells, while malignant (heterogeneous) tumors contain active (cell) cells [6].

Meningioma and Gliomas are low-grade cancer known as benign tumors and high-grade tumors classified as malignant tumors, including astrocytoma and glioblastoma [7]. Glioblastoma is the most malignant type of astrocytoma, the most elevated glioma [8]. Glioblastoma is unique to all other forms of the tumor class from the abnormally rapid growth of blood vessels and the development of necrosis (dead cells) moreor less the tumor [9]. In cancer treatment plans and cancer research, it is essential tosegment the pathological and healthy brain tissues from MRIwith their sub-regions [10]. The segmentation of images remains crucial task for all medical image processing techniques, which consists of eliminating regions of interest from images[11]. [12] This operation is too long, tedious, and in some cases, challenging, given the immense amounts of data that everyimage provides [13]. In

ISSN PRINT 2319 1775 Online 2320 7876

Research Paper

© 2012 IJFANS. All Rights Reserved, Journal Volume 11, Iss 09, 2022

general, when segmenting brain tumorimages, the radiologist considers all these MRI approaches concurrently [14]. Standard brain tumor clinical acquisition protocols provide a high-resolution intra-slice, low inter-slice space [15]. It creates a further obstacle for automated analysis[16]. To overcome all these challenges, a new methodology that has been developed and it's clinically focused and takes advantage not only of advanced imaging technologies takes into account the type of information that is typically available for patient and large-scale clinical therapy plans [17]. Figure 1 (a) shows the 2D model of brain tumor detection, and 1(b) shows the MRI image of a brain tumor

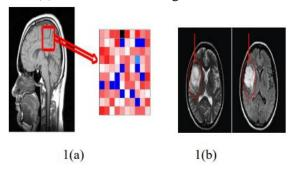

Figure 1: (a) 2D Model of Brain Tumor Detection (b) MRI image of a brain tumor [18]

This work focuses on the automated segmentation of meningioma from MR imaging in multi-spectral brain datasets. One of the few benign tumors determined in the brain region is a meningioma [19]. Accurate tumor identification leads to the development of surgical indications in elderly persons who are carrying intracranial meningioma [20]. In recent years, Support Vector Machine (SVM) methods in MRI segmentation aimed at determining a range of neurological conditions have demonstrated excellent performance Segmentation is used for the identification of contaminated tumor tissues from modes of medical imaging [22]. In image analysis, segmentation is necessary and essential; it is a procedure of dividing an image into various blocks or regions which share common and identical characteristics like gray level, texture, color, contrast, boundaries, and brightness [23].

The significant contribution of this paper is:

- To propose Fully Automated Heterogeneous Segmentation using Support Vector Machine (FAHSSVM) for brain tumor detection and segmentation.
- To design an Extreme learning machine algorithm for the classification and feature extraction of MRI images.
- The experimental results show high accuracy in detecting brain tumors with the help of datasets.

The remainder of the paper discussed as follows: Section 1 and Section 2 discussed the importance of detecting brain tumor and background review. In section 3, a Fully Automated Heterogeneous Segmentation using Support Vector Machine (FAHS-SVM) has been proposed for brain tumor segmentation based on deep learning techniques. In section 4, the experimental results have been demonstrated. Finally, section 5 concludes the research article.

#### **Background Review and Features of this** II. **Research Paper**

P.Mohamed Shakeel et al. [24] proposed the machine learningbased Back propagation neural network (MLBPNN) method for brain tumor classification systems. Besides, the system can help doctors utilizing order and package calculations to scan the picture cell by coloring telephone qualities. The various steps needed in the preparation of the images from biopsy pictures to locate a disease include acquisition, upgrading and division, extraction, picture representation, characterization, and essentialmanagement. MLBPNN is analyzed using infrared sensorimaging technology in this study. Instead, when the entirestructure is degraded in some subsystems, the multidimensionalmachine existence of distinguishing neural proof unbelievablydecreases. This image sensor is integrated via a WirelessInfrared Imaging Sensor that transfers the warm tumor data to amedical

ISSN PRINT 2319 1775 Online 2320 7876

Research Paper

© 2012 IJFANS. All Rights Reserved, Journal Volume 11, lss 09, 2022

specialist to screen the well-being situation and tousefully control the level of ultrasound measurement, especially if elderly patients in remote areas are present.

Ali ARI et al. [25] introduced the Extreme learning machinelocal receptive fields (ELM-LRF) for brain tumor classificationand detection. First of all, nonlocal means and methods of localsmoothing have been utilized to neglect noises. In the secondstep, the use of ELM-LRF identified cranial magnetic resonance(MR) images as malignant or benign. The tumors were segmented in the third phase. The purpose of this study wasonly to use cranial MR images that have mass. The classification exactness of cranial MR images is 96.2 % in the experimental studies. The findings analyzed showed that the efficiency of the suggested approach was higher that ofother recent literature studies. Experimental results have shownthat it is an effective method that can be used diagnosecomputer-aided brain tumors.

Nilesh Bhaskarrao Bahadur et al. [26] initialized the BerkeleyWavelet Transformation and Support Vector Machine (BWTSVM) for image analysis for Magnetic Resonance images basedBrain Tumor identification and feature extraction. Theyexplored histogram-based and texture-based features with anapproved MR brain tumor classification classifier. The tests forbrain tumor diagnosis can be seen quickly and accurately from the experimental results in the various images in contrast withmanual identification by clinical experts or radiologists. The different performance variables show a better result with theproposed algorithm by enhancing other parameters such asPSNR, mean, MSE, precision, specificity, sensitivity, coefficient of dice. Jason J. Corso et al. [27] introduced the MultilevelSegmentation by Weighted Aggregation (MSWA) for braintumor segmentation. A new way of automatically segmentingheterogeneous imaging data is to bridge the gap between affinity-based, bottom-up, and top-down model-based methods. The paper's significant contribution is a Bayesian

algorithm forintegrating soft model tasks in the measurement of affinities thatare usually free of The effective computational approach exceeds current techniques in order of magnitude thatoffers comparable or enhanced results. Their quantitative outcomes show that model affinities are integrated into the segmentation procedures for the hard case of brain tumors. This approach blends the essential section of each voxel with the essential part of the graph hierarchy. The system is independent of each voxel, and the neighborhood data is integrated implicitly because the graphical hierarchy is agglomerated.

Pradeep Kumar Mallick et al. [28] suggested the Deep wavelet Auto Encoder and Deep Neural Network (DWA-DNN) for Brain Magnetic classification Resonance image for cancer recognition. This paper proposes a Deep Wavelet (DWA) Auto Encoder image compression technique, which combines the Auto Encoder essential feature extraction function with the transform wavelet image decomposition method. The mixture of both has a tremendous impact on the reduction of the feature set to continue to identify with DNN. The suggested DWA-DNN image classifier was reviewed, and a brain picture dataset was taken. In comparison to other classifiers like Auto Encoder - DNN or DNN, the efficient criterion for the DWA-DNN was compared, and the approach suggested summarizes the methods that exist. The tests of the DWA-DNN approach proposed to show that it is much more accurate and any predictive than other deep methodology. Further finding a way to combine DNN with many other improvements in the Auto Encoder would be far more interesting to see the impact or results within the brain MRI dataset [29-33].

To overcome these issues, in this paper, a Fully Automatic Heterogeneous Segmentation using Support Vector Machine (FAHS-SVM) has been proposed for brain tumor segmentation based on deep learning techniques. A supervised method for

ISSN PRINT 2319 1775 Online 2320 7876

Research Paper

© 2012 IJFANS. All Rights Reserved, Journal Volume 11, Iss 09, 2022

the segmentation of the brain image, which is the Support Vector Machines (SVM) classification process, has been utilized. To use the support vector machine (SVM) can identify brain tumors in many MRI modalities. The proposed system reviews segmentation as a classification issue. More accurately, because it is crucially faster than other classification techniques, because of its robustness in generalization precipitation and its capacity to manage volume information, the SVM classification method ensures segmentation.

#### III. **Fully Automatic** Heterogeneous Segmentation using Support Vector **Machine (FAHS-SVM):**

In this study, a Fully Automatic Heterogeneous Segmentation using Support vector machine (FAHS-SVM) for brain tumor detection and segmentation. Figure 2 describes the proposed **FAHS-SVM** method architecture. Magnetic Resonance Imaging is a diagnostic tool for human anatomy study and testing. Increased tumor vascularity leads to preferential uptake of thecontrasting agent and can be utilized better to view the tumorsof the normal tissue around them. When the contrast injectionsare performed repeatedly, the dynamic nature of contrast uptakecan be tested, which can increase the distinction betweenmalignant or benign diseases.

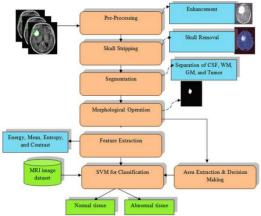

Figure 2: The proposed FAHS-SVM method architecture

### i) Pre-Processing:

The primary operation of pre-processing is to enhance the quality of the Magnetic Resonance images and to make them suitable for further processing via a human visual for people or computers. Pre-processing leads to improving specific Magnetic Resonance image parameters like the enhanced SNR ratio, the improvement of the visual look of the Magnetic Resonance Image, the elimination of unnecessary noise, and the underseen parts from the picture, smoothing the region's inner part and retaining its edges. To apply adaptive contrast improvement based on a changed sigmoid feature to enhance the SNR ratio and, therefore, the quality of the raw Magnetic Resonance images.

## ii) Skull Stripping:

Skull stripping is a major biomedical image analysis procedure. It is essential for a practical test of brain tumors from MR images, in which all non-brain tissue in brain imaging is removed. Skull stripping enables additional brain tissues like skull, skin, and fat to be extracted in brain images. There are a variety of skull stripping techniques available, some of which are common include the use of an automated skull stripping by image contour, segmentation-and morphological stripping of the skull, and hector graphic analysis or thresholdbased skull stripping.

### iii) Morphological Operation and Segmentation:

In the first stage, the pre-processed brain Magnetic Resonance image will be transformed into a binary image with a threshold of 128 for the cutoff. Pixel values higher than the specified thresholds are mapped as white, with other regions marked as black; these two allow various regions to be generated around the disease. In the second stage, an erosion process of morphology is used to extract white pixels. Eventually, the eroded area and the original image are separated into two equal areas, and the region with black pixels from the eroding is counted as a mask of brain Magnetic Resonance image. In this paper, wavelet transformation is used for the efficient segmentation of the brain Magnetic Resonance image. Figure 3 shows the fully

ISSN PRINT 2319 1775 Online 2320 7876

Research Paper

© 2012 IJFANS. All Rights Reserved, Journal Volume 11, lss 09, 2022

automatic heterogeneous segmentation. Figure 3(a) shows the axial image and its segmentation figure 3(b) Coronal image and its segmentation figure 3 (c) Sagittal images and its segmentation.

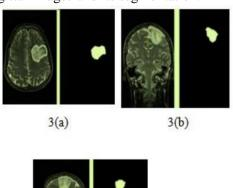

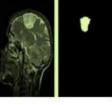

3(c)

Figure 3: Fully Automatic Heterogeneous segmentation (a) Axial image and its segmentation (b) Coronal image and its segmentation (c) Sagittal image and its segmentation

A wavelet is a function stated over a limited time interval with an average value of null. The transformation wavelet method is used to create features, operators, and data into different frequency components, which allows every component to bediscretely studied. All wavelets are produced from a basic wavelet utilizing the translation and scaling procedure stated by equation (1); A simple wavelet is called a mother wavelet due to the other wavelets it is the point of origin.

$$\varphi_{w,\tau} = \frac{1}{\sqrt{w}} \varphi\left(\frac{r - \tau}{w}\right) \tag{1}$$

As shown in equation (1), where w and are the translation and scale factors correspondingly.

The efficient way of the depiction of image transformation and is a piecewise constant function and it generates a different pixel position in the 2D plane via translation and scaling of wavelet and expressed as,

$$\alpha_{\theta}^{\varphi}(\tau, w) = \frac{1}{w^2} \alpha_y^{\varphi}(3^w(y - j), 3^w(x - i)), \tag{2}$$

As shown in equation (2), where and w are translation and scale variable of the wavelet transformation. The only constant term sufficiently depicts an image mean value; in the single term, the coefficient value is shown

$$\alpha_0 = \frac{1}{\sqrt{9}} \left[ v \left( \frac{y}{3}, \frac{x}{3} \right) \right] \tag{3}$$

The morphological procedure is used for extracting the limits of the brain images. Conceptually, only the relative order of the pixel values is restructured in morphological operation, not their mathematical values, and only binary images can, therefore, be processed. Dilatation operations are intended to insert pixels into an object's boundary area and to delete pixels from the object boundary zone. Addition and pixel removal operations depend on the structuring aspect of the selected picture from or to the boundary region of objects. The results of the experiment provided by the proposed procedure are shown for the segmented results of the CSF, GM, and WM, classes, and the tumor region extracted.

#### iv) Feature Extraction:

It is the set of superior-level image details, including contrast, shape, color, and texture. In reality, texture analysis is a crucial attribute for the vision and machine learning systems of humans. It is utilized efficiently by choosing prominent features to maximize the precision of the diagnostic system. Due to the complex structure of different tissues like CSF, WM, and GM in the brain images MR, it's a crucial challenge to obtain relevant features. The diagnosis of the tumor (tumor stage) could be enhanced by textual observations and analyses, as well as the therapy response assessment. Some of the useful features can be found below in the mathematical formula.

**A. Mean:** The mean of an image is determined by summing up an image total pixel values divided by the total pixel value of an image.

ISSN PRINT 2319 1775 Online 2320 7876

Research Paper

© 2012 IJFANS. All Rights Reserved, Journal Volume 11, Iss 09, 2022

$$N = \left(\frac{1}{n \times m}\right) \sum_{y=0}^{n-1} \sum_{x=0}^{m-1} f(y, x)$$
 (4)

B. Standard Deviation: The SD is the second central moment in which an observed population can be described as the probability distribution and to calculate of inhomogeneity. A better value shows a good level of intensity and great contrast between the edges of an image.

$$SD(\rho) = \sqrt{\left(\frac{1}{n \times m}\right) \sum_{y=0}^{n-1} \sum_{x=0}^{m-1} (f(y,x) - N)^2}$$
 (5)

C. Entropy: Entropy is measured to characterize the textured image randomness and is defined as

$$D = -\sum_{y=0}^{n-1} \sum_{x=0}^{m-1} f(y,x) \log_2 f(y,x)$$
 (6)

**D. Skewness:** Skewness is a symmetry attribute or symmetry absence. The Skewness is called defined as a random variable Y.

$$W_l(Y) = \left(\frac{1}{n \times m}\right) \frac{\sum (f(y, x) - N)^3}{SD^3} \tag{7}$$

#### IV. **Experimental Result Analysis**

# (i) Dice Similarity Coefficient

The Dice similarity coefficient is utilized to assess the results quantitatively. In a manual segmentation, the ground truth has been established. The manual segmentation of the tumor tissues has not available for healthy tissues, however. Therefore, it can be assessed quantitatively only the exactness of the tumor segmentation. Only visual inspection has necessary to determine the accuracy of the segmentation of healthy tissues qualitatively. Dice similarity coefficient is an overlap measure between two images and defined as,

$$Dice(B, A) = 2 \times \frac{|B_1 \wedge A_1|}{(|B_1| + |A_1|)}$$

As shown in equation where e is the expert's ground truth and is a tumor region extracted fromal gorithmic predictions. The dice coefficient, the maximum value 1, and the minimum value are 0, while the higher value means a good overlap between the two images. Figure 5 shows the Dice similarity coefficient for the proposed FAHS-SVM method.

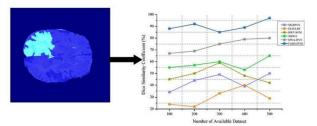

Figure 5: Dice Similarity Coefficient

Table 1 demonstrates the dice similarity coefficient of the proposed FAHS-SVM method (Mean and Standard Deviation).

The gross tumor region, including active, necrotic, and edema parts, comprises a gross tumor volume (GTV). The findings are provided with and without regularization for intra-and interpatient (leave-oneout cross-validation). The dice coefficients for each sub-region of the tumor are lower. The results, however, show once again that if no hierarchical regulation is applied, the Dice coefficient is worse.

Table 1: Dice Similarity Coefficient

Numbe r of Availab le Dataset s	MLBPN N	EL M- LRF	BW T- SVM	MSW A	DW A- DNN	FAH S- SVM
100	34.5	24.4	45.6	55.7	66.1	89.3
200	42.1	21.6	50.9	56.3	74.4	92.4
300	48.2	32.5	56.4	57.3	75.8	85.6
400	39.6	40.4	48.7	54.2	83.4	91.2
500	50.4	29.8	43.6	65.1	85.6	97.6

### (ii) Segmentation Accuracy Analysis

The accuracy of our automated system is similar to the valuesrecorded for manual segmental interobserver variability. Finally, a robust initialization of labeling is created, taking bothSVM and highprofile candidate regions into account. Results ofthe validation experiment on multi-parametric images showedthat increased accuracy in segmentation relative to stateof-the-art methods could be achieved. Tissues with brainstructures are and their intensity complex, features notsufficient to precisely segment the tumor. To improve theaccuracy of segmentation, texture features are used. The texturalfeatures are evaluated based on texture analysis in this review. Textons are

ISSN PRINT 2319 1775 Online 2320 7876

Research Paper

© 2012 IJFANS. All Rights Reserved, Journal Volume 11, Iss 09, 2022

small image elements generated by imageconvolution with a particular filter bank. The accuracy of segmentation is high when compared to other existing methods. Figure 6 demonstrates the segmentation accuracy analysis of thesuggested FAHS-SVM approaches.

#### V. **CONCLUSION**

This **Fully** Automatic paper presents a Heterogeneous Segmentation using Support Vector Machine (FAHS-SVM) brain identification and segmentation. The accuracy of our automated approach is similar to the values for manual segmentation inter-observer variability. To identify tumor regions by combining intrinsic image structure hierarchy and statistical classification information. The tumor areas described are spatially small and consistent concerning image content and provide an appropriate and robust guide for the consequent segmentation. The proposed method can tumor achieve promising segmentation conjunction with a semi-supervised approach under a local and globalized accuracy system, as is shown by experiments focused on multi-parametric MagneticResonance images. Our experimental results indicate that themethod proposed will help to identify the exact location of thebrain tumor accurately and quickly. The proposed method is, therefore, critical for MR imagery brain tumor detection. The experimental results showed 98.51% of the accuracy of theproposed technology in the detection of abnormal and normaltissues in Magnetic Resonance images. The findings lead to theend that the suggested approach is sufficient for the inclusion of primary diagnostic and radiologist or clinical experts in supportof clinical decision systems.

### REFERENCE

1. Mohsen, H., El-Dahshan, E. S. A., El-Horbaty, E. S. M., & Salem, A.B. M. (2018). Classification using deep learning neural networks forbrain tumors. Future Computing and Informatics Journal, 3(1), 68-71.

- 2. Isın, A., Direkoğlu, C., & Sah, M. (2016). Review of MRI-basedbrain tumor image segmentation using deep learningmethods. Procedia Computer Science, 102, 317-324.
- 3. Rathi, V. G. P., & Palani, S. (2015). Brain tumor detection and classification using deep learning classifiers on MRIimages. Research Journal of Applied Sciences, Engineering, and Technology, 10(2), 177-187.
- 4. Sobhaninia, Z., Rezaei, S., Noroozi, A., Ahmadi, M., Zarrabi, H., Karimi, N., ... & Samavi, S. (2018). Brain tumor segmentation using deep learning by of images. arXiv type-specific sorting preprintarXiv:1809.07786. 5. Pan, Y., Huang, W., Lin, Z., Zhu, W., Zhou, J., Wong, J., & Ding, Z.(2015, August). Brain tumor grading based on neural networks and convolutional neural networks. In 2015 37th Annual InternationalConference of the IEEE Engineering in Medicine and BiologySociety (EMBC) (pp. 699-702). IEEE.
- 6. Hussain, S., Anwar, S. M., & Majid, M. (2018). Segmentation ofglioma tumors in the brain using deep convolutional neuralnetwork. Neurocomputing, 282, 248-261.
- 7. Dong, H., Yang, G., Liu, F., Mao, Y., & Guo, Y. (2017, July). Automatic brain tumor detection and segmentation using unit-basedfully convolutional networks. An annual conference on medicalimage understanding and analysis (pp. 506-517). Springer, Cham.
- 8. Sajjad, M., Khan, S., Muhammad, K., Wu, W., Ullah, A., & Baik, S.W. (2019). Multi-grade brain tumor classification using deep CNNwith extensive augmentation. data Journal of computationalscience, 30, 174-182.
- 9. Korfiatis, P., Kline, T. L., & Erickson, B. J. (2016). Automatedsegmentation of hyperintense regions in FLAIR MRI using deeplearning. Tomography, 2(4), 334.

ISSN PRINT 2319 1775 Online 2320 7876

Research Paper © 2012 IJFANS. All Rights Reserved, Journal Volume 11, Iss 09, 2022

10. Hussain, S., Anwar, S. M., & Majid, M. (2017, July). Brain tumorsegmentation using cascaded deep convolutional neural network.